Normal Bronchial Anatomy by Bronchoscopy



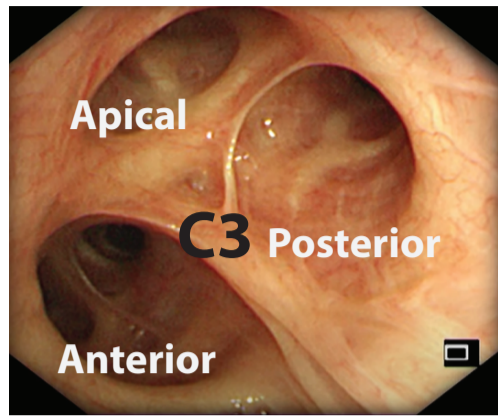

Right Upper Lobe



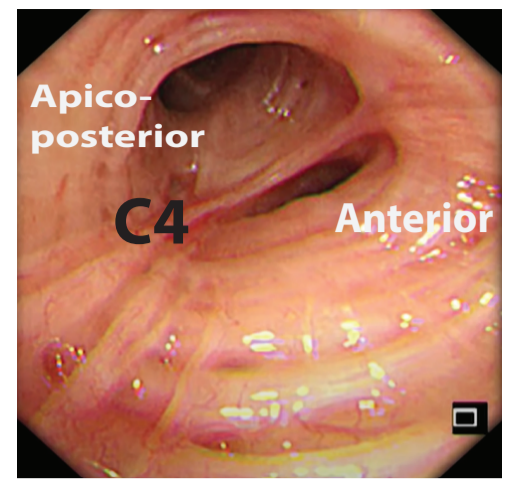

Left Upper Lobe



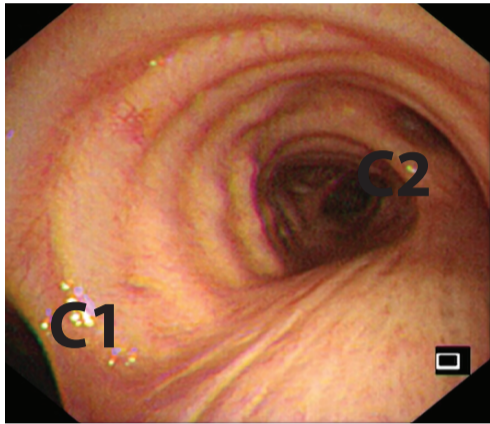

Right Main Bronchus



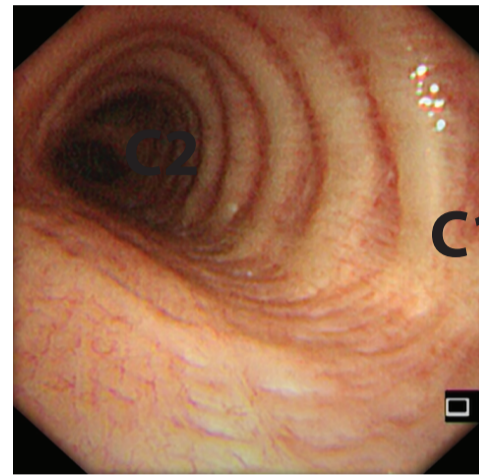

Left Main Bronchus



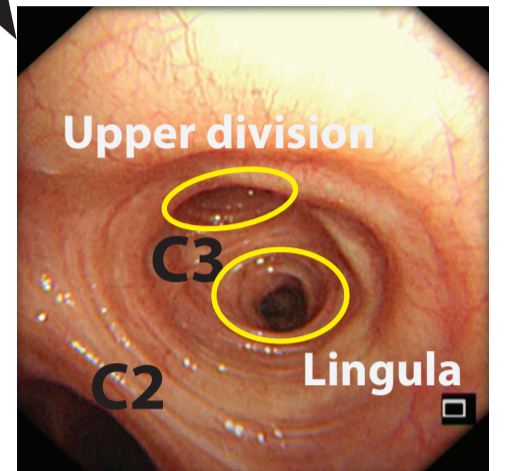

Upper Lobe Bronchus



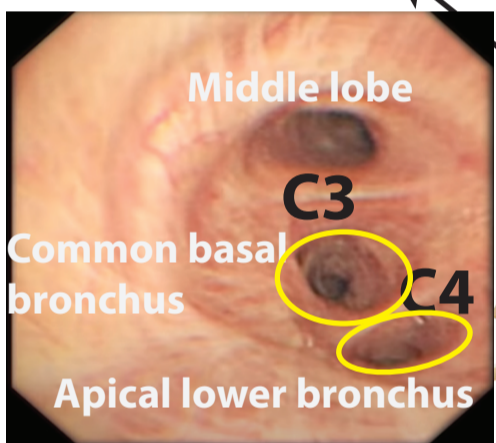

Bronchus Intermedius



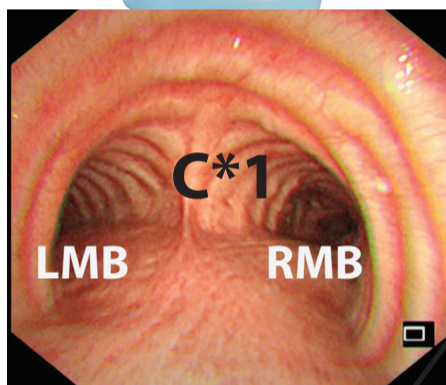

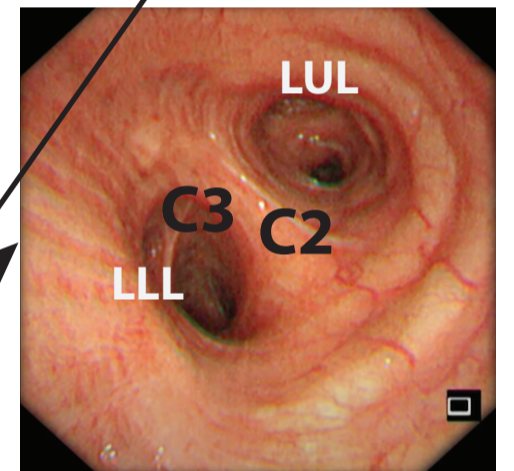

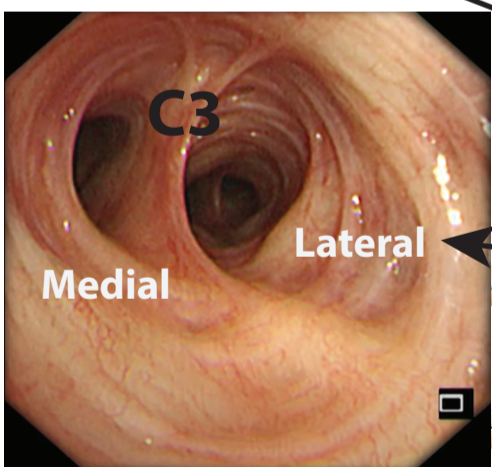

Right Middle Lobe



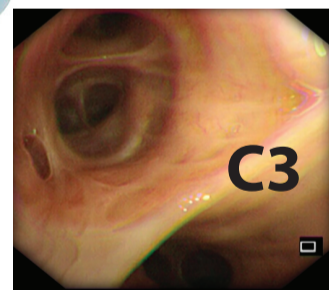

Apical Segment (LLL)



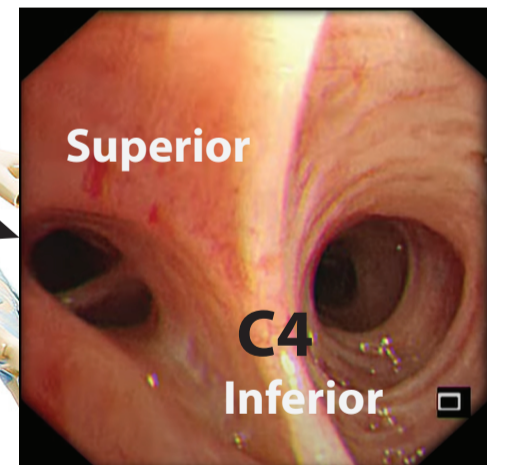

Lingula Segments



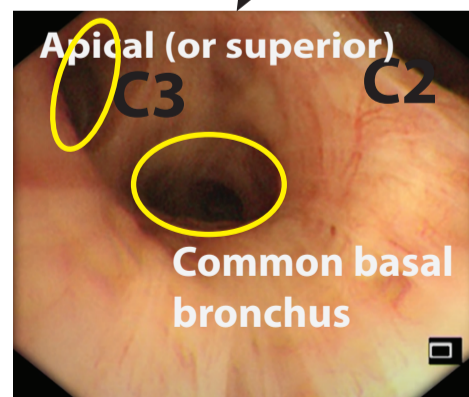

Lower Lobe Bronchus



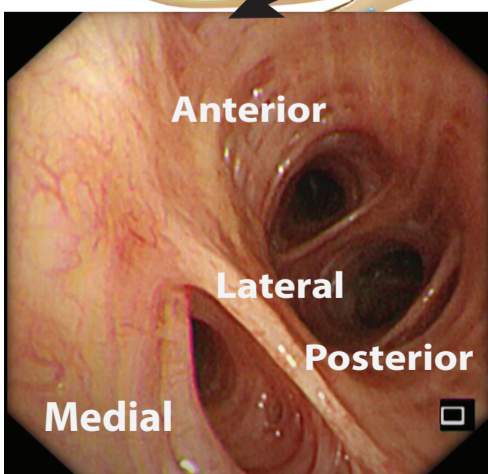

Right Lower Basal Segments

